Coronary OCT and Cardiac MRI to Determine Underlying Causes of MINOCA in Women

Harmony Reynolds MD on behalf of the HARP Investigators:

Akiko Maehara MD, Raymond Kwong MD, Tara Sedlak MD, Jacqueline Saw MD, Nathaniel Smilowitz MD, Ehtisham Mahmud MD, Janet Wei MD, Kevin Marzo MD, Mitsuaki Matsumura, Ayako Seno MD, Anais Hausvater MD, Caitlin Giesler MD, Nisha Jhalani MD, Catalin Toma MD, Bryan Har MD, Dwithiya Thomas MD, Laxmi Mehta MD, Jeffrey Trost MD, Puja Mehta MD, Bina Ahmed MD, Kevin Bainey MD, Yuhe Xia, Binita Shah MD, Michael Attubato MD, Sripal Bangalore MD, Louai Razzouk MD, Ziad Ali MD DPhil, Noel Bairey Merz MD, Ki Park MD, Ellen Hada, Hua Zhong PhD, Judith Hochman MD

AHA SFRN Funded Research

Sarah Ross Soter Center for Women's Cardiovascular Research









Myocardial infarction with non-obstructive coronary arteries (MINOCA)

- MINOCA defined as:
 - MI meeting the universal definition
 - < 50% stenosis in all major epicardial arteries on angiography
 - Normal appearance or mild-moderate atherosclerosis
 - No specific alternate diagnosis for the clinical presentation (e.g., PE, sepsis, myocarditis)
- Occurs in 6-15% of MI, disproportionately affects women
- 4-year rate of MACE: 24%, 5-year mortality: 11%
- Pathogenesis is varied, leading to uncertainty about treatment





AHA Go Red for Women Strategically Focused Research Network Sarah Ross Soter Center for Women's Cardiovascular Research Women's Heart Attack Research Program (HARP)

Objectives - to determine frequency of:

- Vascular causes of MINOCA on optical coherence tomography (OCT)
- Myocardial abnormalities on cardiac MRI (CMR) ischemic or non-ischemic
- Various underlying etiologies identified based on OCT + CMR

Woman with MI **MINOCA** OCT referred for cath Clinical Study Cardiac MRI with intent to Cath (3 Vessel) Consent (within 1 week) perform PCI • LGE MI-CAD (≥50% stenosis) or angiographic SCAD Imaging for edema Patients with an T2-weighted alternate Not eligible for imaging explanation for OCT + CMR T1 mapping troponin elevation LV function were not enrolled

Core laboratories blinded to detailed clinical information, results of other imaging tests.

OCT Core Lab

Dr. Akiko Maehara, Cardiovascular Research Foundation

CMR Core Lab

Dr. Raymond Kwong, Brigham and Women's Hospital

Angiography Core Lab

Dr. Ziad Ali, Cardiovascular Research Foundation



Scientific Sessions Demographics and Presentation



301 women with clinical diagnosis of MI, 16 sites \Longrightarrow 170 MINOCA \Longrightarrow 23 OCT contraindications, \Longrightarrow 145 OCT \Longrightarrow 116 CMR

Demographics and History	Women with MINOCA (n=145)
Age, years (median, IQR)	60 [52, 69]
Race/ethnicity other than white, non-Hispanic, %	50%
Hypertension, %	46%
Diabetes mellitus, %	16%

MI Presentation	Women with MINOCA (n=145)
Peak troponin, median (IQR)	0.94 ng/mL [0.34, 4.38]
Peak troponin as multiple of local upper limit of normal, median (IQR)	17 x ULN [7x, 61x]
STEMI presentation	3.5%
Segmental wall motion abnormality on echocardiogram (N=111)	44%
Coronary angiogram reported as normal by site	54%
Maximal % stenosis by core laboratory, median (IQR)	30% [26%, 37%]



OCT Findings



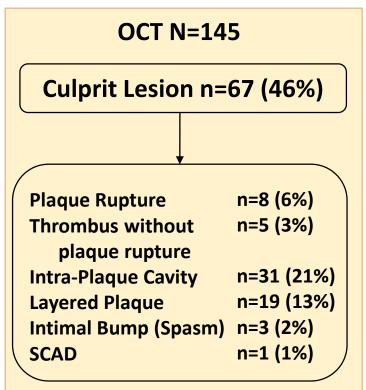

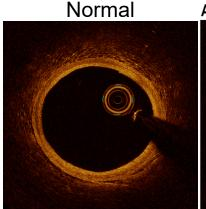

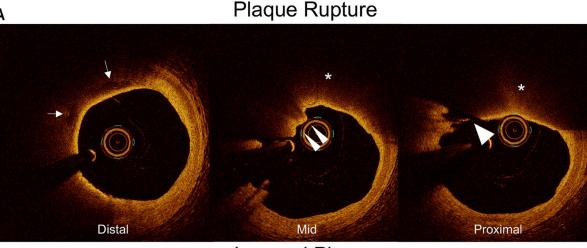

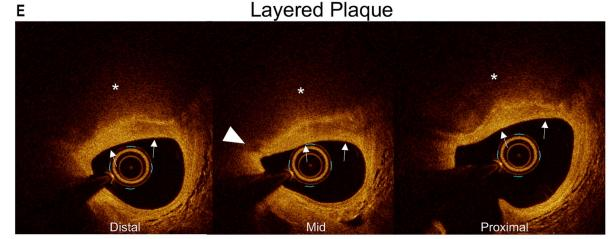

No major complications of OCT; transient spasm in 46

Multivariable analysis: culprit associated with age, abnormal angiography per site, diabetes, but <u>not</u> troponin or angiographic stenosis severity per core laboratory



CMR Findings (N=116)



Infarction n=38 (33%)

Regional Injury n=24 (21%)

Non-Ischemic n=24 (21%)

Myocarditis n=17 (15%)

Takotsubo Syndrome n=4 (3%)

Other Cardiomyopathy n=3 (3%)

Normal n=30 (26%)

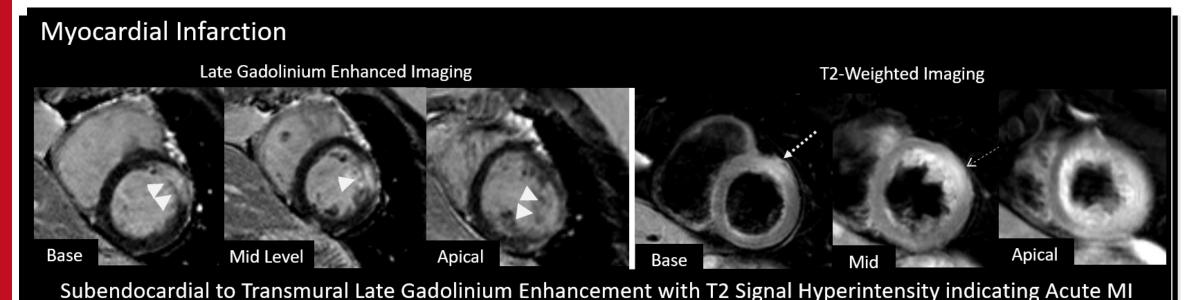

Multivariable analysis: abnormal CMR associated with higher peak troponin, creatinine and diastolic BP but not OCT culprit lesion or angiographic stenosis severity

No troponin threshold below which abnormal CMR unlikely





Integration of OCT and CMR N=116

Cause Identified	n=98 (85%)
Myocardial infarction	n=74 (64%)
Myocarditis	n=17 (15%)
Takotsubo Syndrome	n=4 (3%)
Non-Ischemic Cardiomyopathy	n=3 (3%)

No cause identified n=18 (15%)

- OCT culprit → CMR evidence of infarction or regional ischemic injury in 69%
- Ischemic CMR findings (LGE or regional injury) → 44% no OCT culprit
 - Suspect coronary artery spasm, thromboembolism (or missed culprit lesion)
- Multi-modality imaging (OCT+CMR) → 85% with cause identified
 - OCT alone: 46% (p<0.001)
 - CMR alone: 74% (p=0.001)

44-year-old woman with no CAD risk factors, chest pain and heavy menstrual bleeding, hemoglobin 7, peak troponin 3.25 ng/mL

LAD Plaque Rupture in Thin Cap Fibroatheroma Causing Small, Transmural Infarction at the Terminus of the LAD

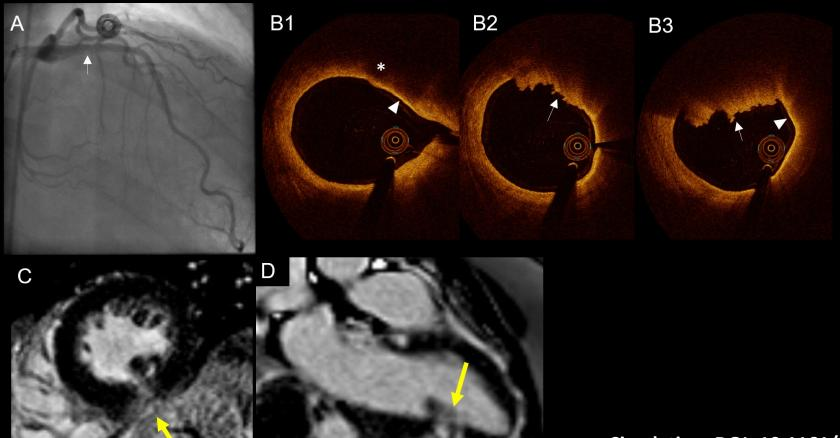

Circulation: DOI: 10.1161/CIRCULATIONAHA.120.052008



Limitations

- Relatively small sample size, very few STEMI cases
- Myocardial edema in a single coronary territory considered to be evidence of ischemic injury, but regional myocarditis cannot be excluded
- No spasm testing, No control group, not all women had 3-vessel OCT and CMR
- Limited to women





Multi-modality imaging (OCT + CMR) abnormal in 85% of women with MINOCA

- OCT and CMR provided useful diagnostic information, independently and in combination
- CMR findings correlated well with OCT culprit lesions, demonstrating that non-obstructive culprit lesions frequently cause MINOCA
- Coronary artery spasm or thromboembolism likely caused MI/regional ischemic injury in cases without OCT culprit
- Mechanisms of MINOCA in women were often similar to mechanisms of MI-CAD: atherothrombosis with possible contribution of coronary artery spasm
- These findings have implications for secondary prevention treatment after MINOCA

Thanks to AHA, HARP participants and investigators

Manuscript available in Circulation: DOI: 10.1161/CIRCULATIONAHA.120.052008